



PET DOCTORS VETERINARY CLINIC

Canine Report

Patient Name:Cerezo,ELLEN

Age:1

Sex:Female

Patient ID:2022-04-19-0005

Diagnostic

HD	2.86 cm Avg	BD_GA	9w1d
HD_GA	9w0d	BD_EDD	2022-04-20
HD_EDD	2022-04-21	Average GA	9w
BD	4.80 cm Avg	Average EDD	2022-04-21

Ultrasound Image:



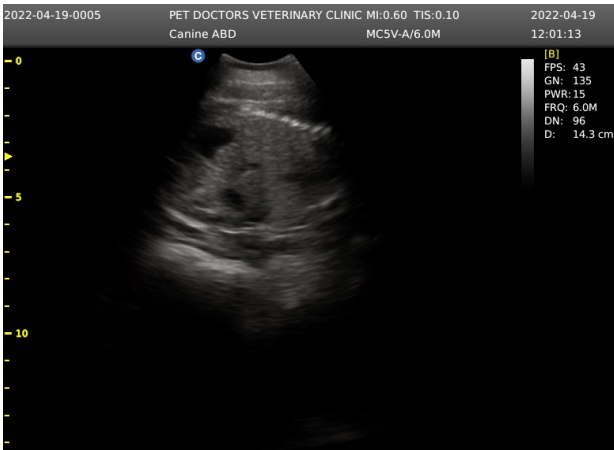

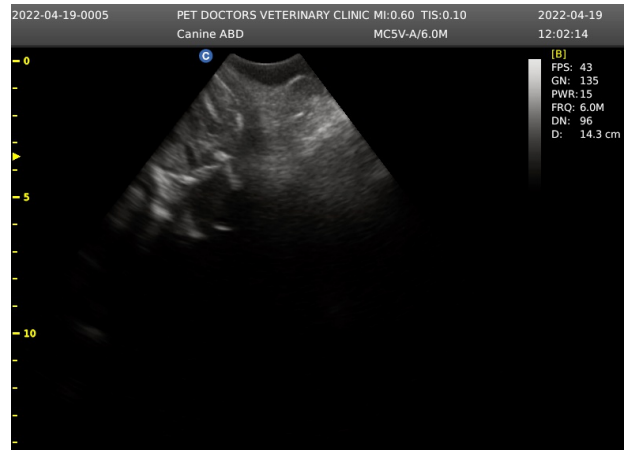

Description

Tips

Doctor's signature(or stamp)

Date

This report is used for clinical reference only, Not used as prove material.