

Pet Doctors Veterinary Supplies and Services

Blood Morphology Analysis Report

Pet Name: Mushu
Gender: Male
Sample ID: 260702006

Owner Name: Maria Mielcha Sotelo
Age: 7M
Sample Type: Blood

Species: Feline
Patient or Visit NO.:
Time Tested: 02/07/2026 17:48:48

Test	Result	Unit	Reference Range	Low	Normal	High
1.WBC						
1-1WBC	8.09	10 ⁹ /L	3.26-19.00			
1-2Neu#	7.04	10 ⁹ /L	1.75-11.50			
1-3Nst#	0.43	10 ⁹ /L	0.00-1.00			
1-4Nsg#	6.61	10 ⁹ /L	2.10-11.00			
1-5Nsh#	0.00	10 ⁹ /L	0.00-0.50			
1-6Lym#	0.64	10 ⁹ /L	0.73-7.86			
1-7Mon#	0.31	10 ⁹ /L	0.07-1.79			
1-8Eos#	0.10	10 ⁹ /L	0.06-1.93			
1-9Bas#	0.01	10 ⁹ /L	0.00-0.15			
1-10Neu%	86.9	%	30.0-80.0			
1-11Nst/WBC%	5.3	%	0.0-12.0			
1-12Nsg%	81.6	%	35.0-70.0			
1-13Nsh/WBC%	0.0	%	0.0-3.0			
1-14Lym%	7.9	%	7.0-50.0			
1-15Mon%	3.9	%	1.0-13.0			
1-16Eos%	1.2	%	0.5-11.0			
1-17Bas%	0.1	%	0.0-1.5			
1-18Nst/Neu%	6.0	%	0.0-16.0			
1-19Nsh/Neu%	0.0	%	0.0-5.0			
2.RBC						
2-1RBC	8.89	10 ¹² /L	4.60-10.20			
2-2HGB	131	g/L	85-153			
2-3HCT	37.5	%	28.0-49.0			
2-4MCV	42.2	fL	35.0-58.0			
2-5MCH	14.0	pg	10.0-20.0			
2-6MCHC	347	g/L	250-430			
2-7RDW-CV	18.5	%	15.0-26.0			
2-8RDW-SD	28.3	fL	25.1-46.3			
2-9RET#	4.46	10 ⁹ /L	3.66-54.06			
2-10RET%	0.05	%	0.05-1.17			
2-11MCVr	45.2	fL	30.0-120.0			
2-12MCVr-CV	49.7	%	20.0-80.0			
2-13NRBC#	0.00	10 ⁹ /L	0.00-0.10			
2-14NRBC/WBC%	0.00	%	0.00-0.50			
2-15ETG#	0.00	10 ¹² /L	0.00-0.15			
2-16ETG%	0.00	%	0.00-3.00			
2-17SPH#	0.72	10 ⁹ /L	0.00-150.00			
2-18SPH%	0.01	%	0.00-3.00			
2-19AGG#	0.00	10 ⁹ /L	0.00-0.50			
3.PLT						
3-1PLT	228	10 ⁹ /L	100-518			
3-2MPV	14.7	fL	9.9-16.3			
3-3PCT	0.353	%	0.090-0.700			
3-4PDW-CV	70.7	%	40.0-75.0			
3-5PDW-SD	15.9	fL	7.0-31.5			
3-6LPLT#	112	10 ⁹ /L	0-285			
3-7P-LCR	49.3	%	9.0-55.0			
  						



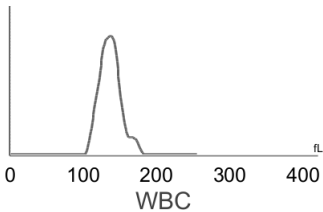

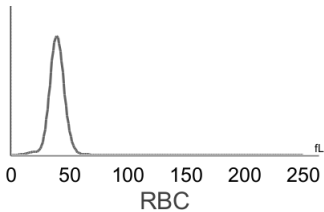

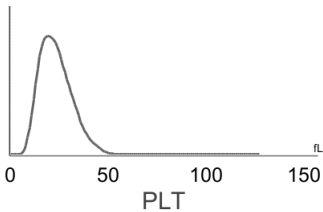

Hospital Tel: +639171533903

Hospital Add: McArthur Highway, San Miguel, Calasiao, Pangasinan



Pet Doctors Veterinary Supplies and Services

Blood Morphology Analysis Report

Pet Name: Mushu
Gender: Male
Sample ID: 260702006

Owner Name: Maria Mielcha Sotelo
Age: 7M
Sample Type: Blood

Species: Feline
Patient or Visit NO.:
Time Tested: 02/07/2026 17:48:48

Distribution Chart



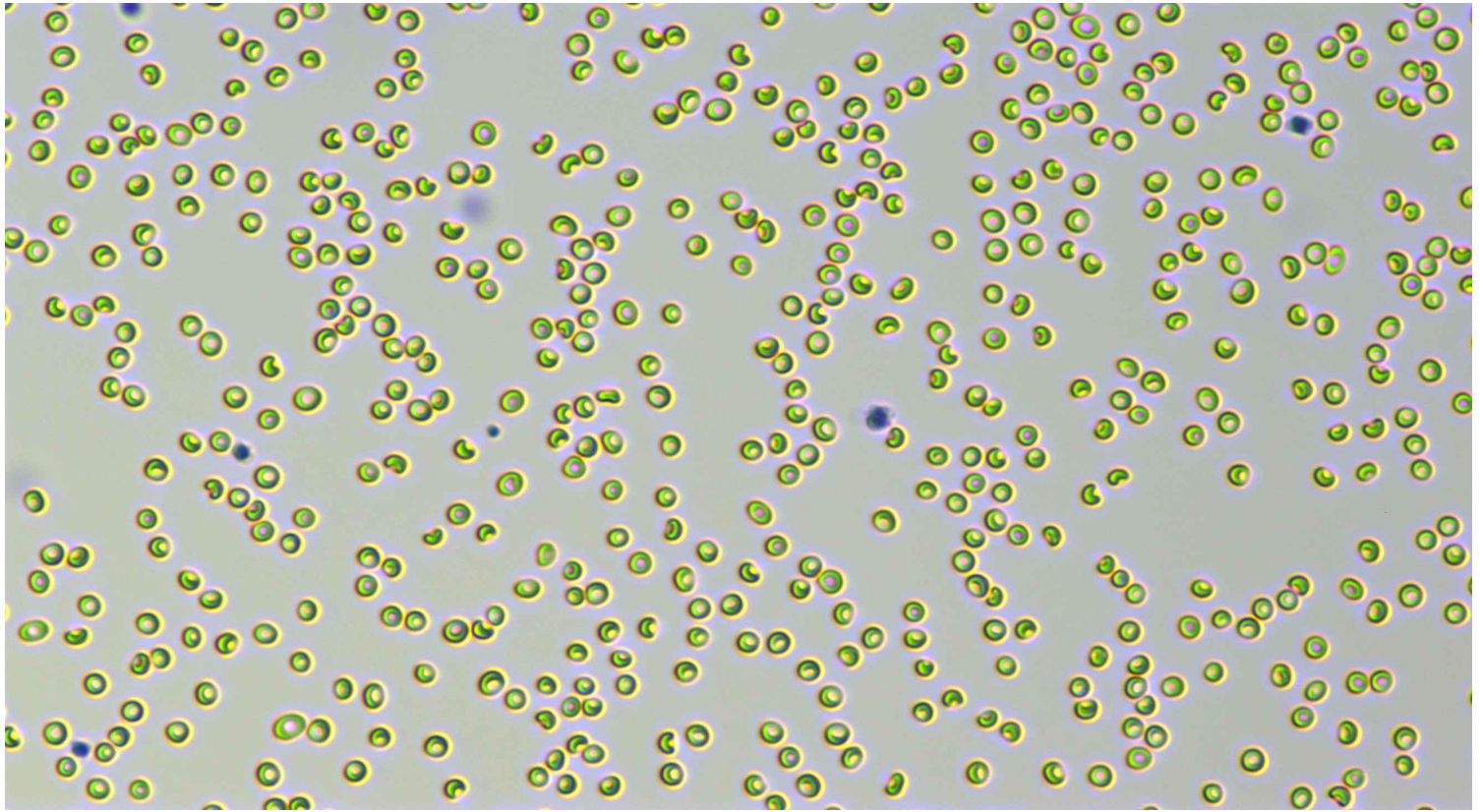

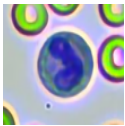

Neutrophil stab granulocytes



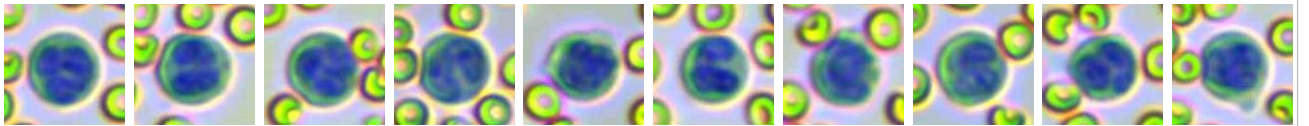

Count: 27.0

Concentration: $0.43 \times 10^9/L$

Percentage: 5.3 Nst#/WBC



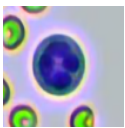

Neutrophil segmented granulocytes



Count: 386.0

Concentration: $6.61 \times 10^9/L$

Percentage: 81.6 Nsg#/WBC



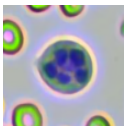

Hypersegmented neutrophils

Count:

Concentration:

Percentage:



Lymphocytes



Count: 39.0

Concentration: $0.64 \times 10^9/L$

Percentage: 7.9 Lym#/WBC

										
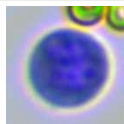

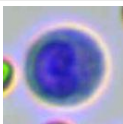

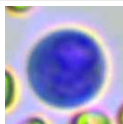

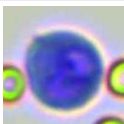

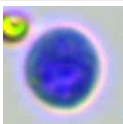

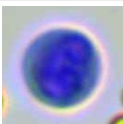

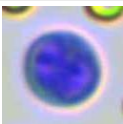

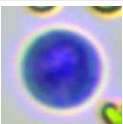

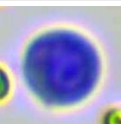

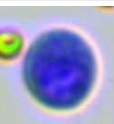

Monocytes	Count: 19.0		Concentration: 0.31 x 10^9/L				Percentage: 3.9 Mon#/WBC			

										
Eosinophils	Count:		Concentration:				Percentage:			

										
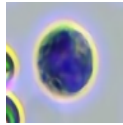

Basophils	Count:		Concentration:				Percentage:			

										
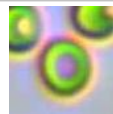

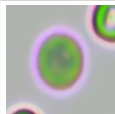

Normocyte	Count: 149735.0	Concentration: 8.89 x 10^12/L		Percentage: 100.0 Normocyte#/RBC		Reticulocytes	Count: 1.0	Concentration: 4.46 x 10^9/L	Percentage: 0.05 RET#/RBC	

										
Nucleated red blood cell	Count:	Concentration:		Percentage:			 Count:	Concentration:	Percentage:	

										
Spherocytes	Count: 34.0	Concentration: 0.72 x 10^9/L		Percentage: 0.01 SPH#/RBC		Agglutinated erythrocytes	Count:	Concentration:	Percentage:	

										
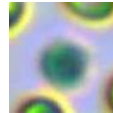

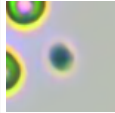

Normal platelets	Count: 2846.0	Concentration: 228 x 10^9/L		Percentage: 50.7 NPLT#/PLT		Large platelet	Count:	Concentration:	Percentage:	

										
Aggregate platelets	Count: 1.0	Concentration: 0.00 x 10^9/L		Percentage:						

Clinical Significance

Lym# **Decreased levels:** It is seen in stress, Cushing's syndrome (Cushing's Syndrome) or use of glucocorticoids, lymphosarcoma, immunosuppressive drugs, and destruction of lymphoid tissue such as lymphangiectasis and lymphadenitis.

Veterinary Technician: not specified

Attending Veterinarian: Dr. Marian Grace Wanagen

Date Reported: 02/07/2026

This report is solely for the received sample and serves as a diagnostic reference for veterinarians.